Polarized light examination



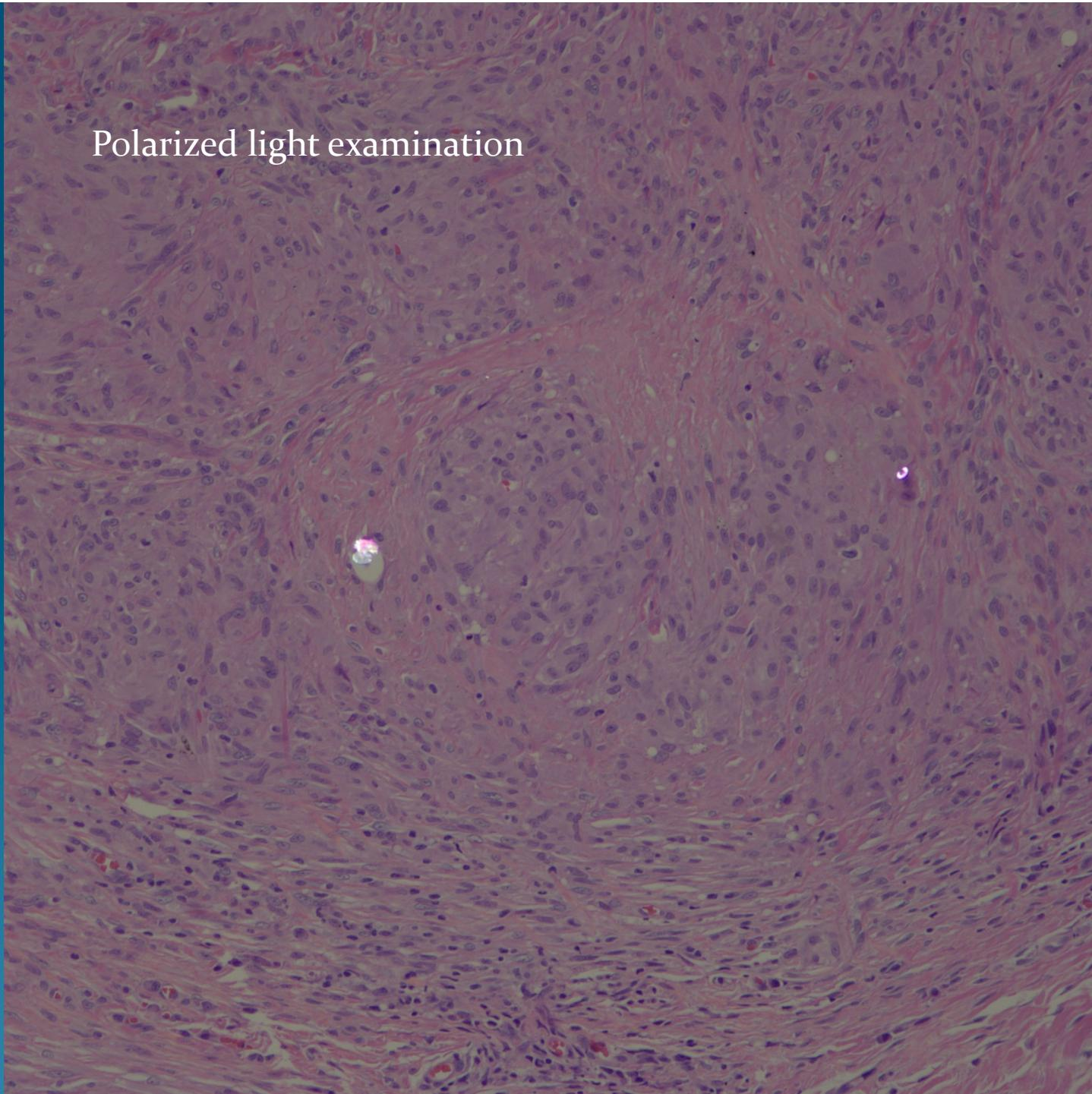

# Sarcoidal-like foreign body reaction

# Pearls



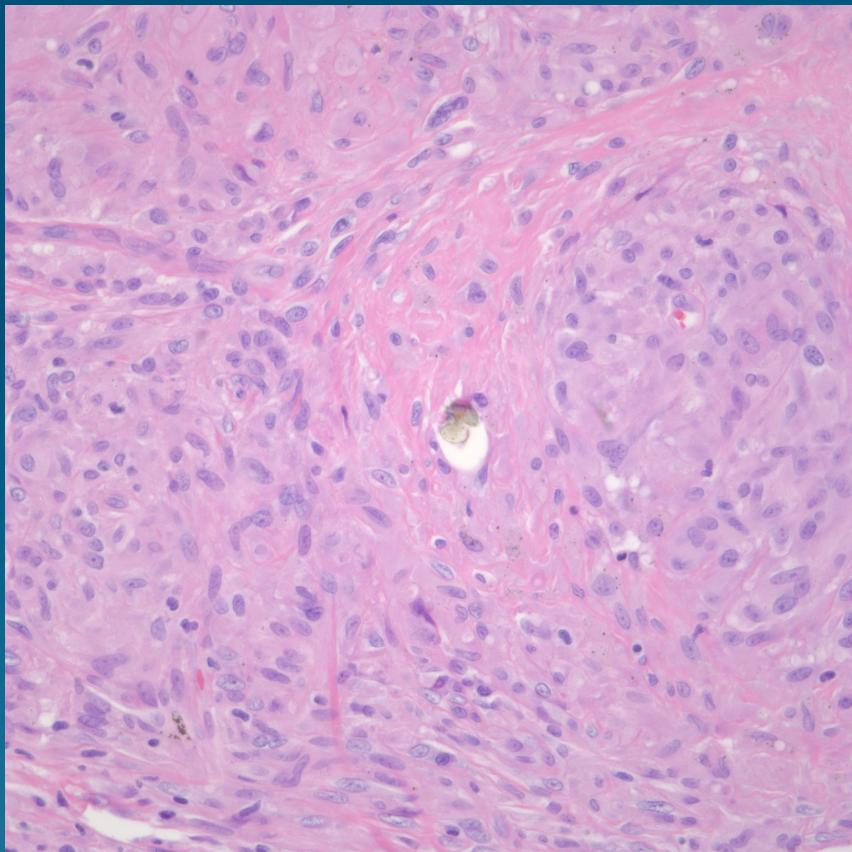

- May histologically mimic sarcoidosis with numerous non-caseating granulomas
- Polarize and obtain microbiological special stains (AFB, Fite, PAS/GMS)
- Even if foreign body is identified, still need to consider systemic sarcoidosis